

1/11

FIG. 1

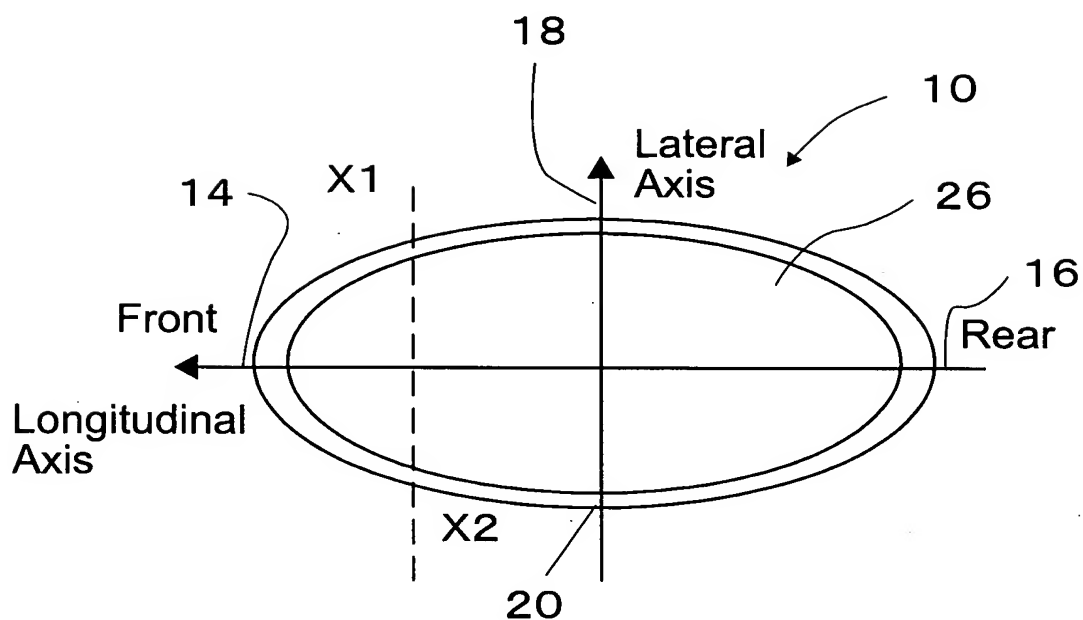

FIG. 2



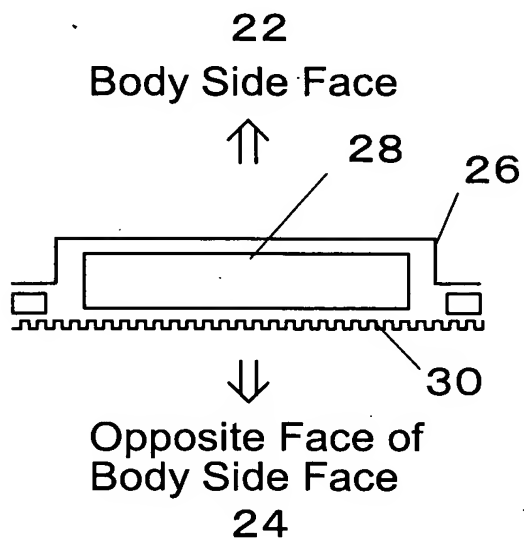

2/11

FIG. 3



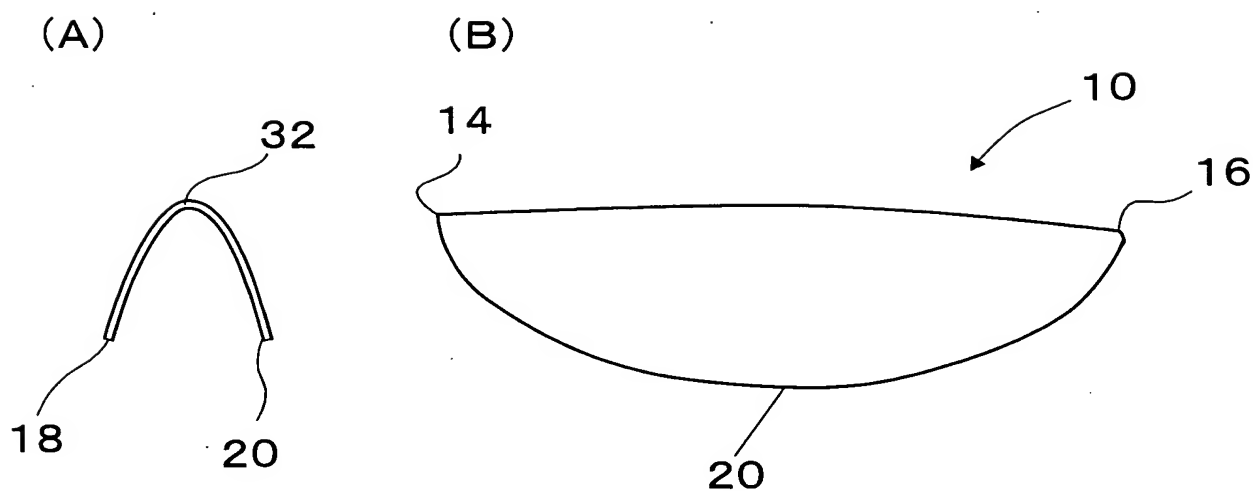

3/11

FIG. 4

(A)



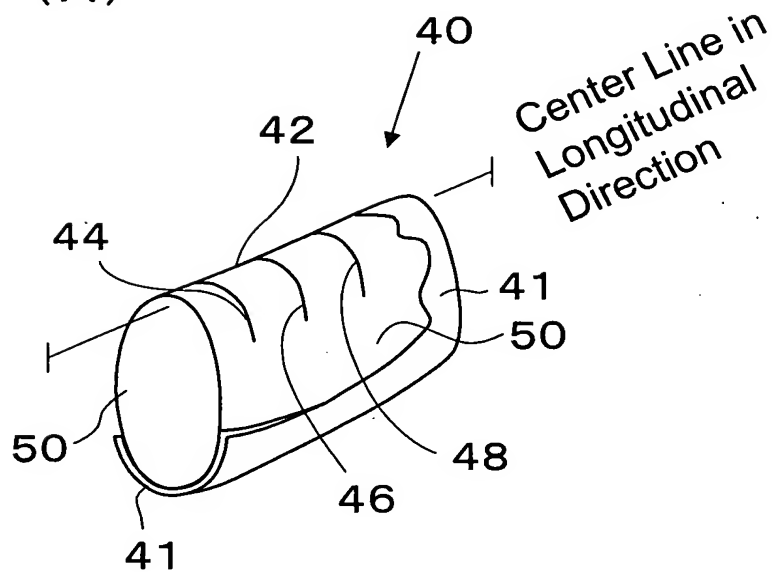

(B)

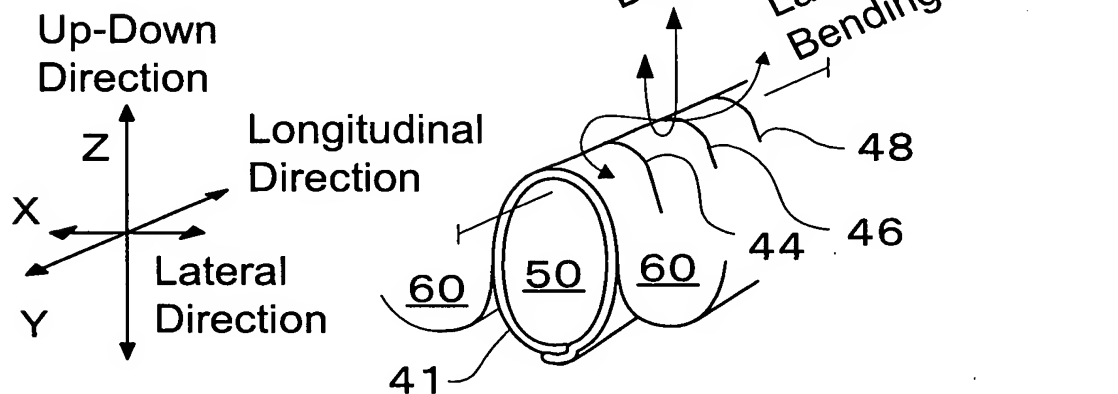

FIG. 5

FIG. 6



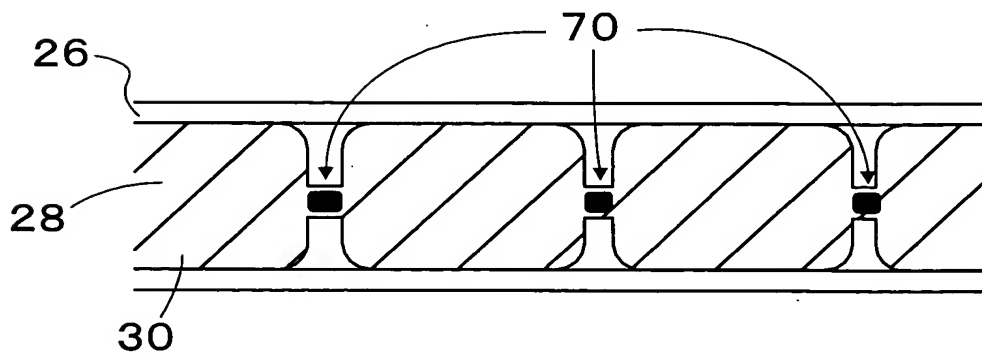

5/11

FIG. 7

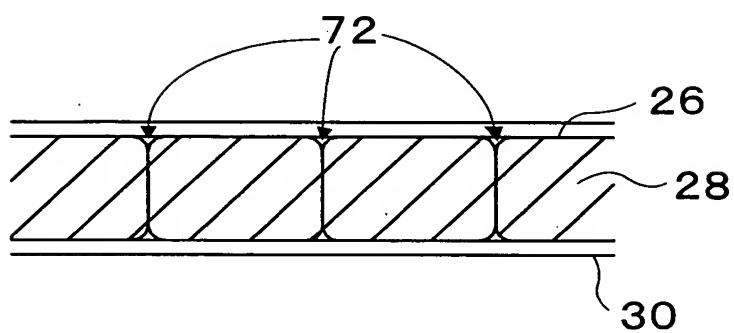

FIG. 8



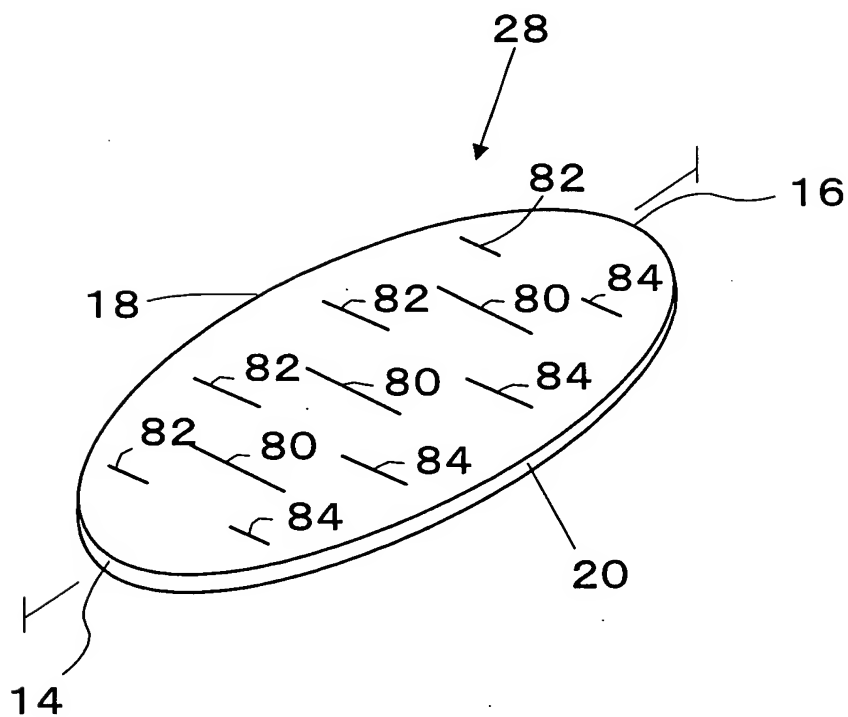

6/11

FIG. 9



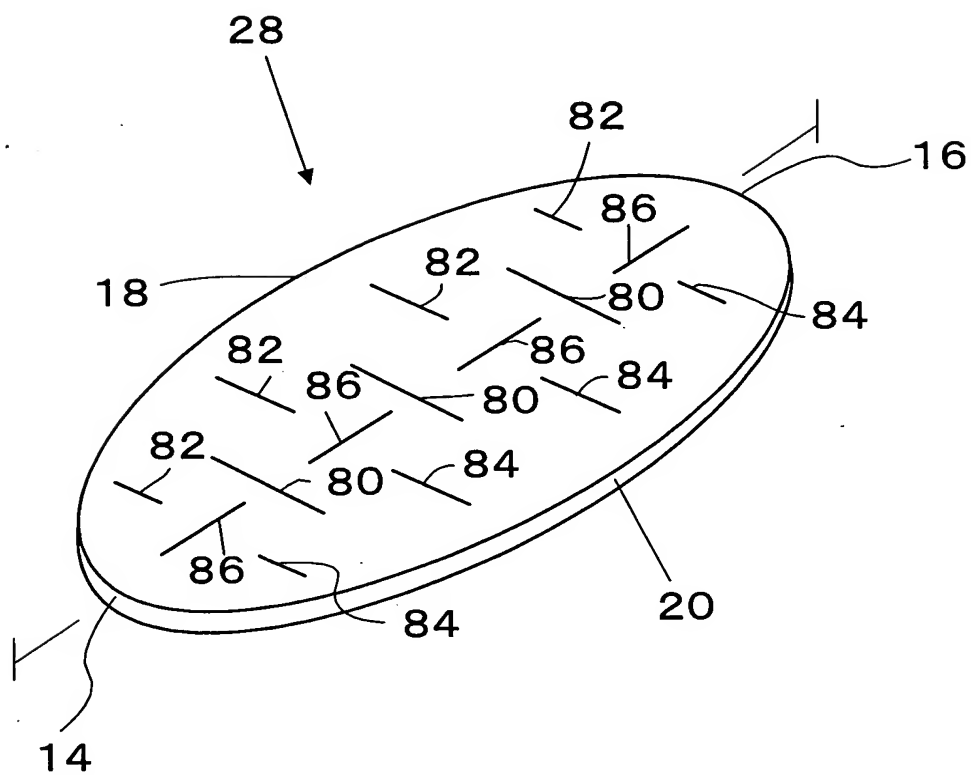

7/11

FIG. 10

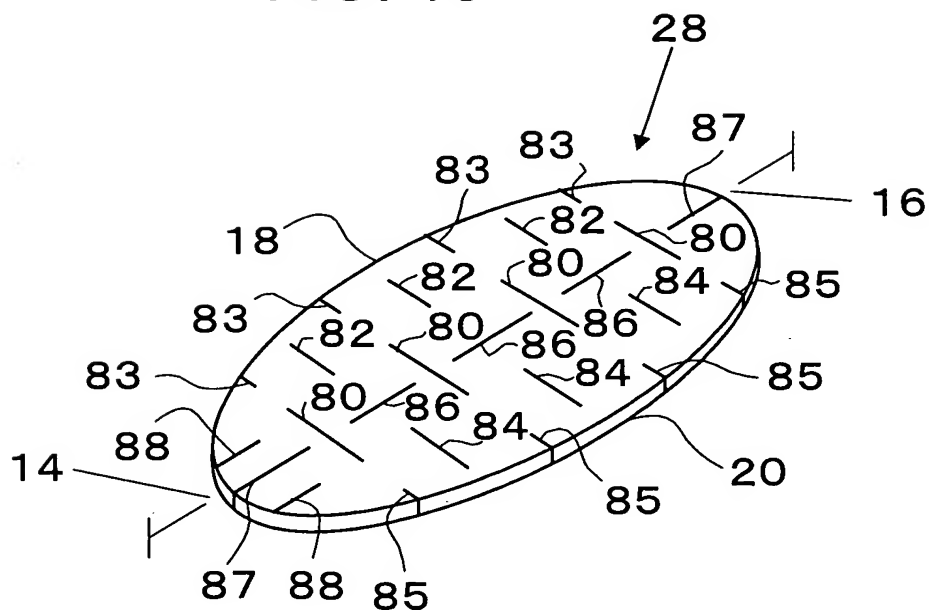

FIG. 11



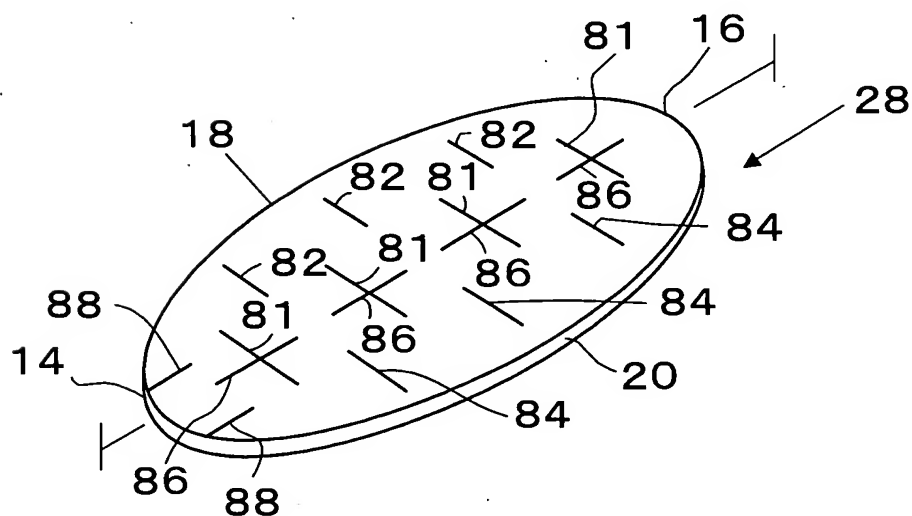

8/11

FIG. 12



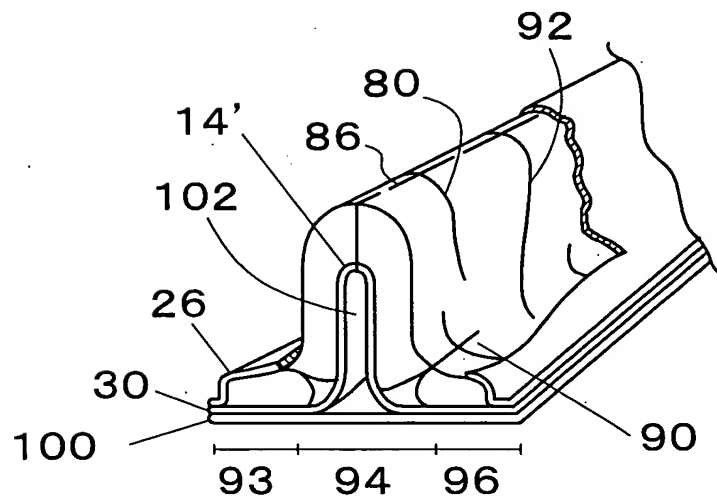

9/11

FIG. 13

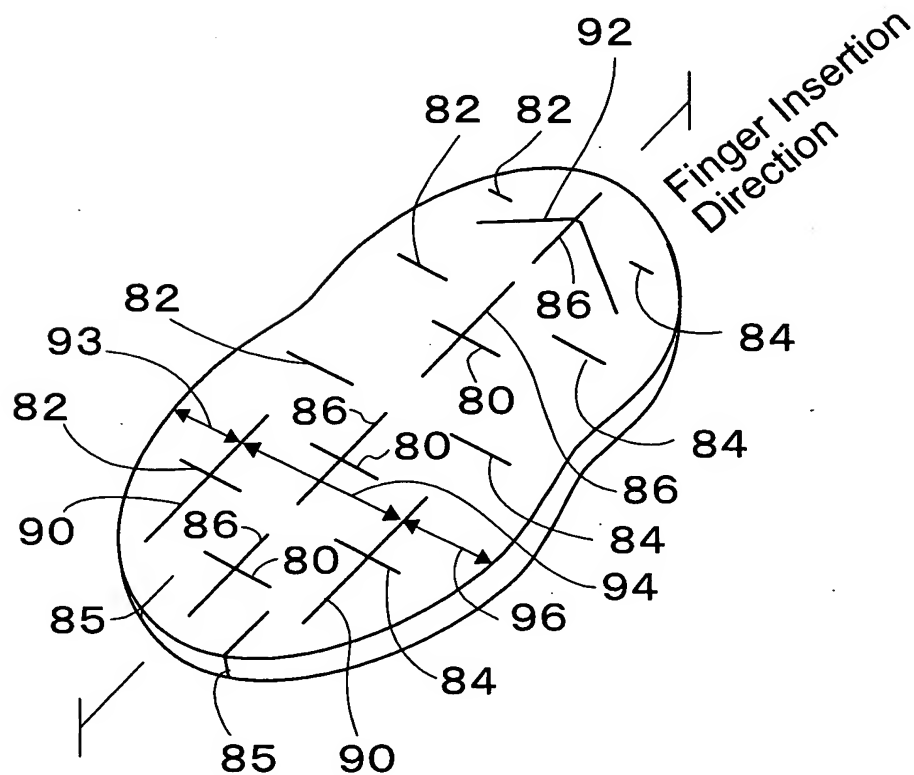

FIG. 14



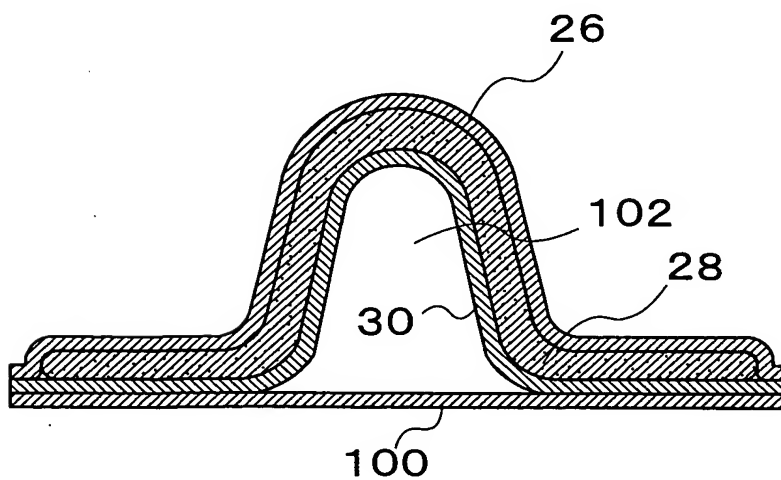

10/11
FIG. 15

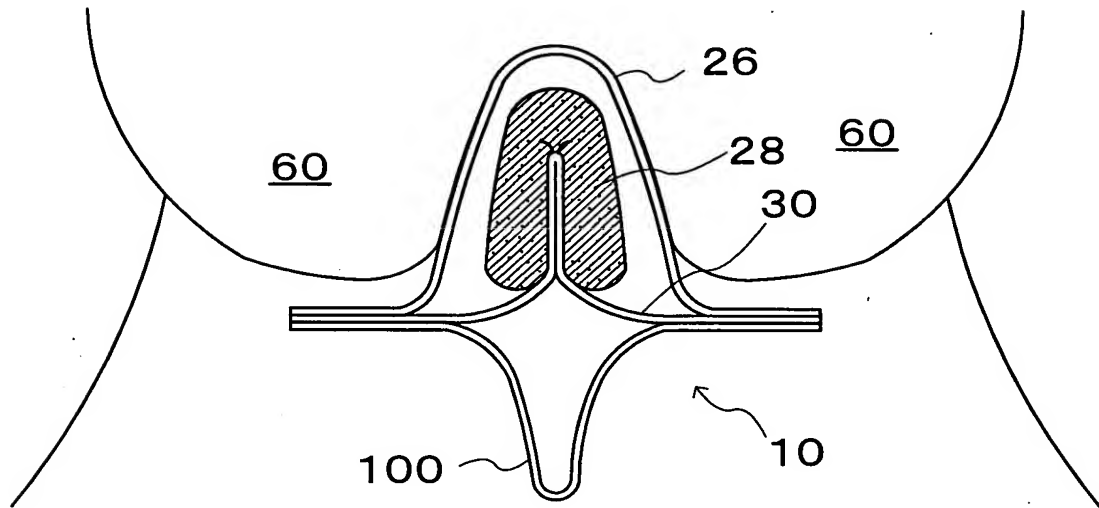

FIG. 16

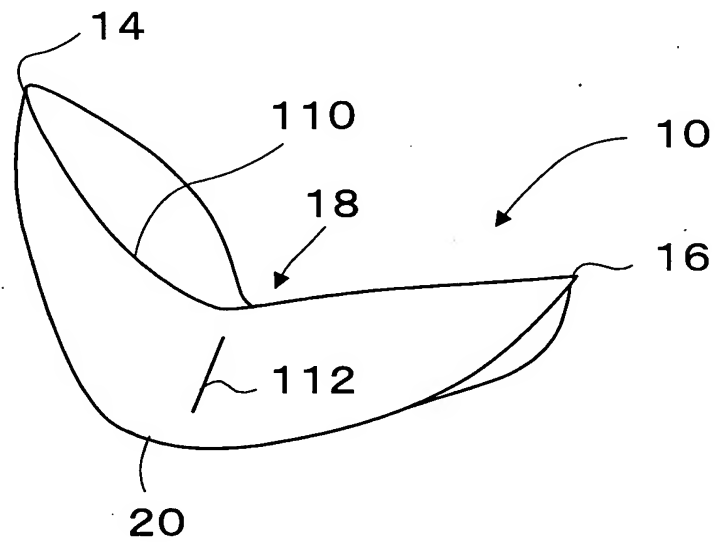

FIG. 17

